cranium



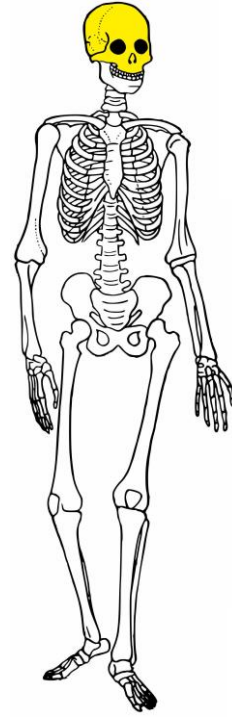

cranium



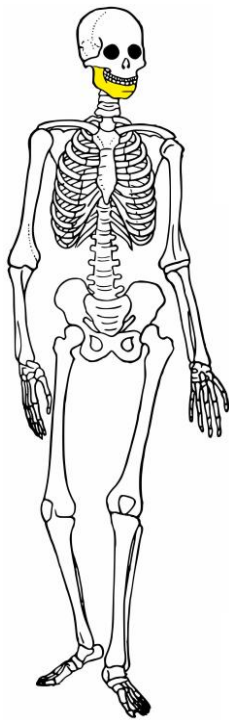

mandible



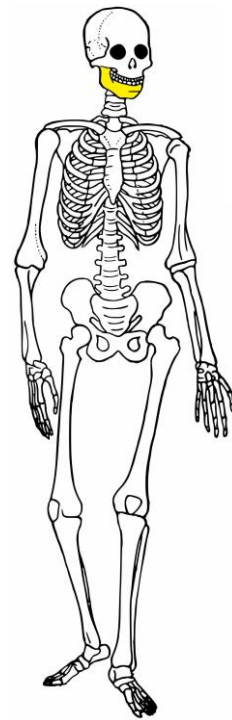

mandible



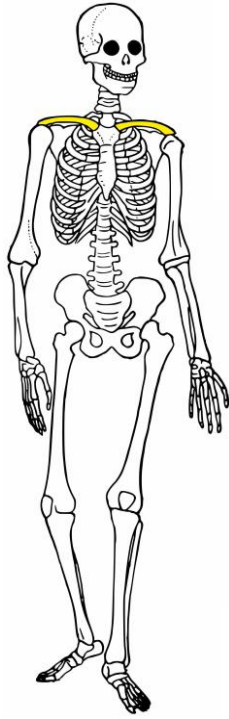

clavicle



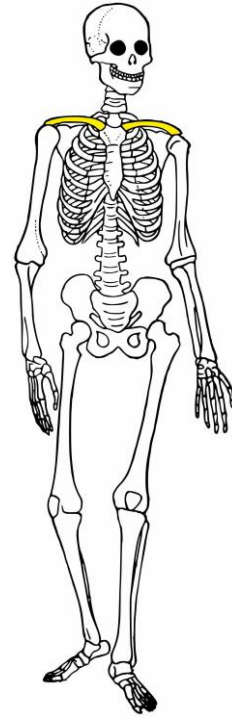

clavicle



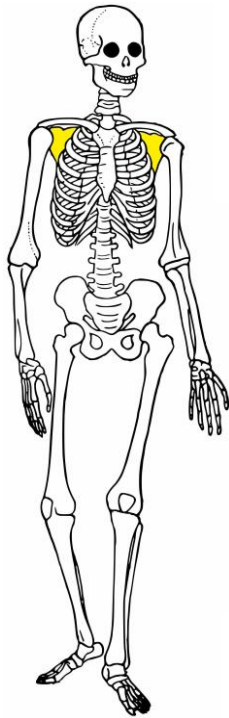

scapula



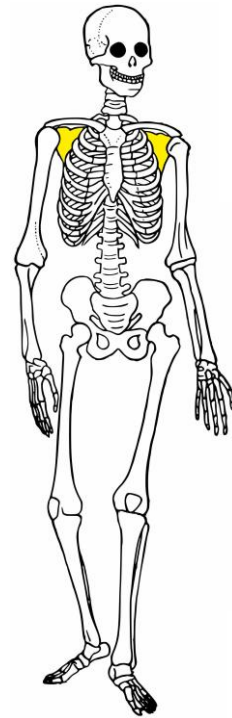

scapula



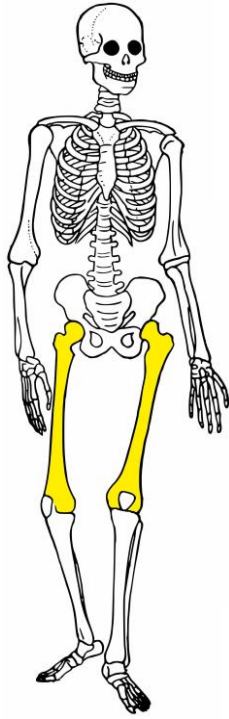

femur



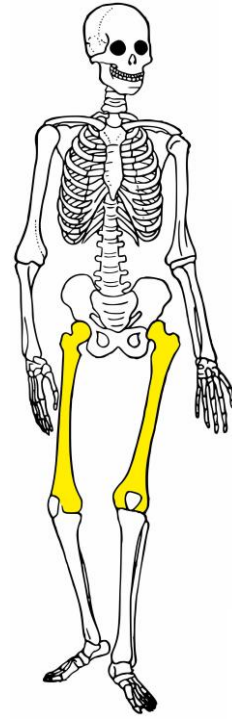

femur



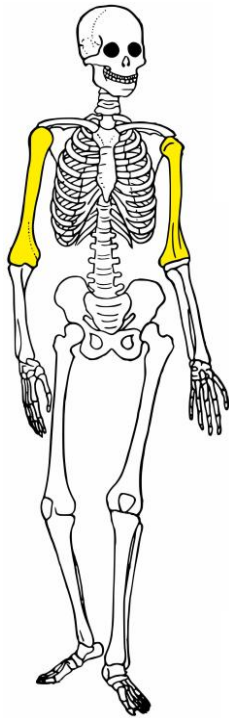

humerus



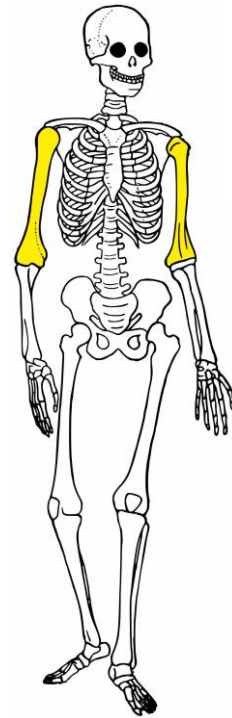

humerus



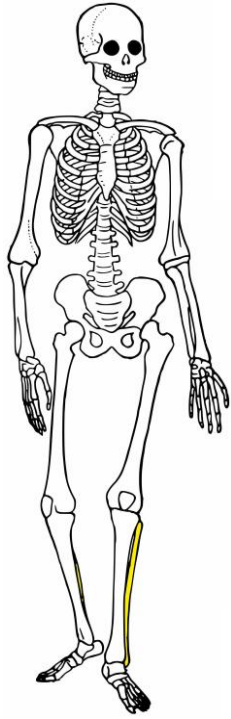

fibula



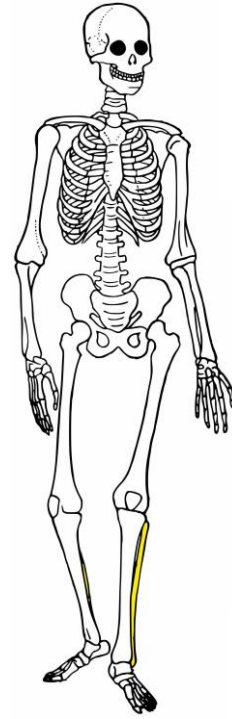

fibula



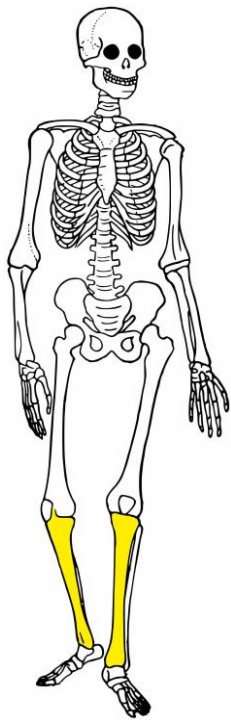

tibia



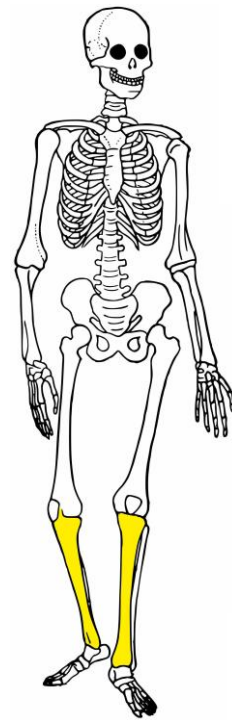

tibia



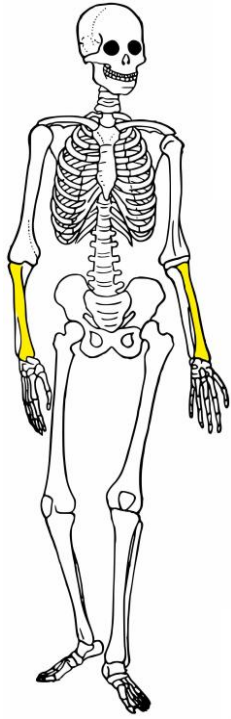

radius



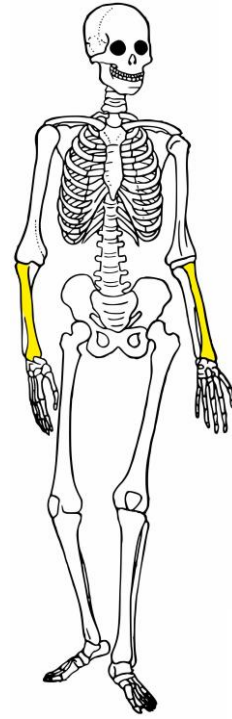

radius



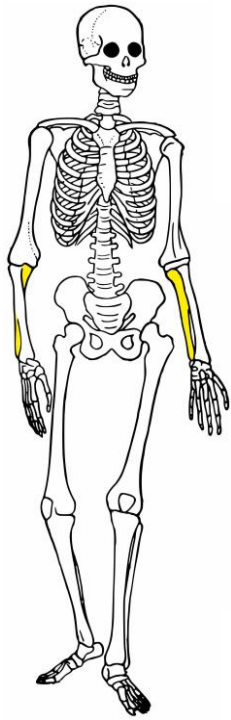

ulna



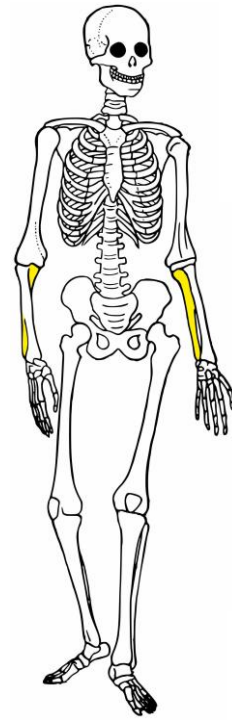

ulna



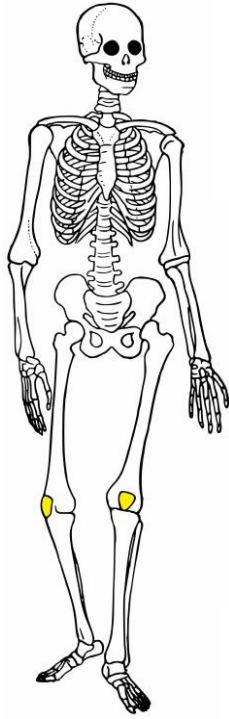

patella



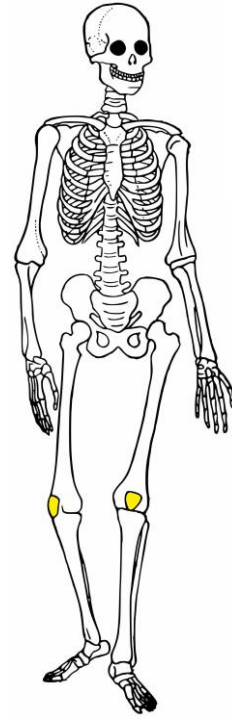

patella



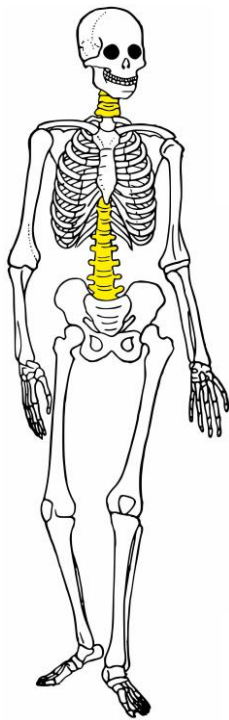

vertebrae



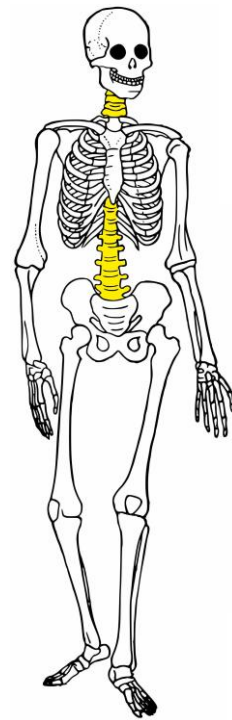

vertebrae



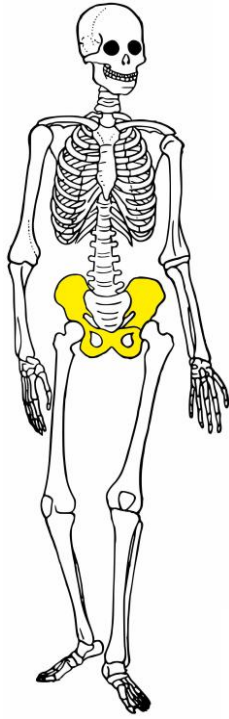

pelvis



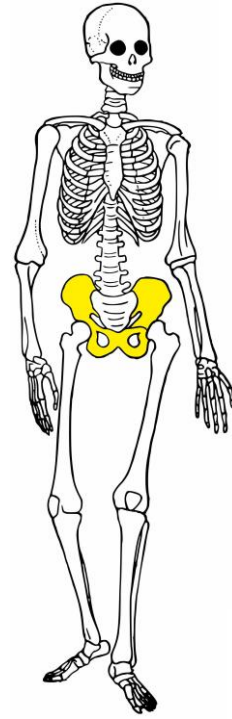

pelvis



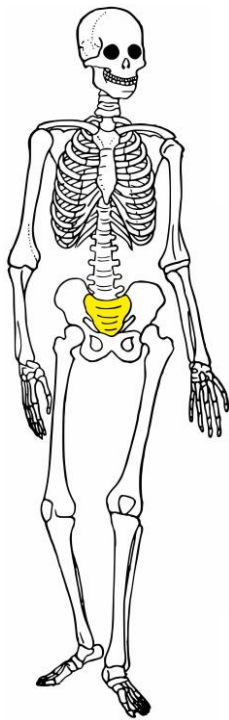

sacrum



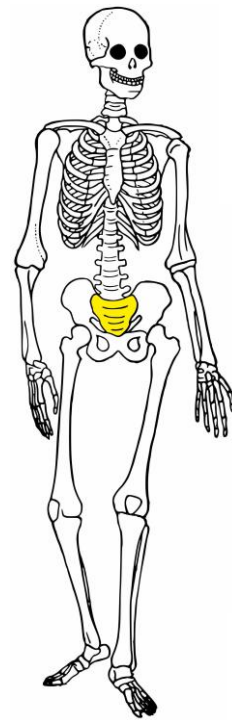

sacrum



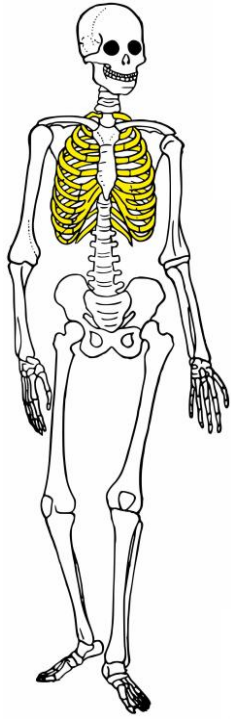

ribs



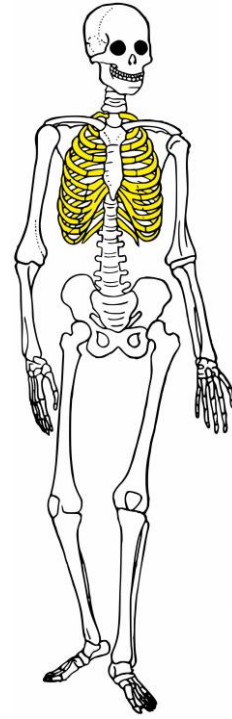

ribs



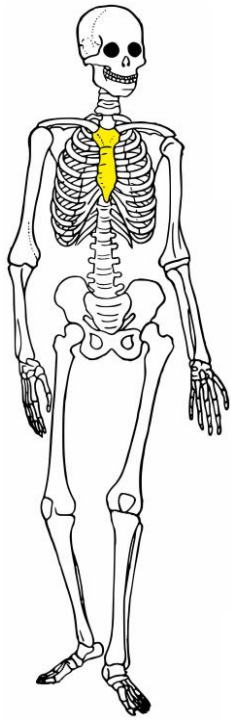

sternum



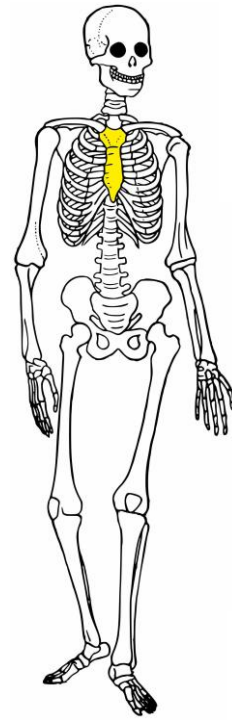

sternum